

where ever
you go....
take a smile
with you



CASE COMPENDIUM

Contact with us: 9849492909
support@mydentaligners.com

Chief Complaint: Spaces in upper front teeth.

Diagnosis: Angles class 1 malocclusion with spacing in upper anteriors and mild crowding in lower anteriors

PRETREATMENT ORAL IMAGES



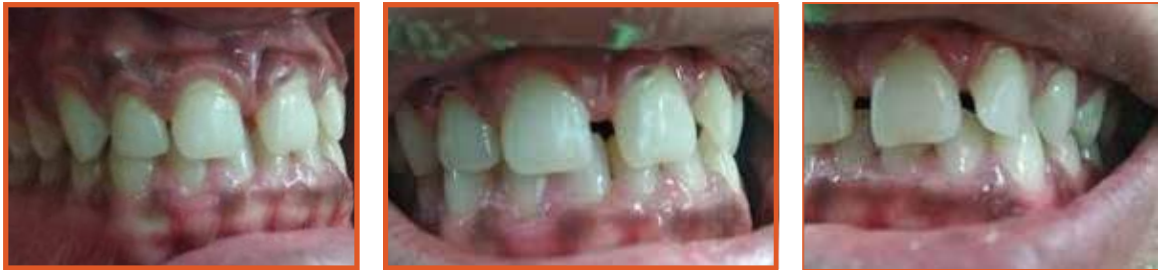

POST TREATMENT ORAL IMAGES



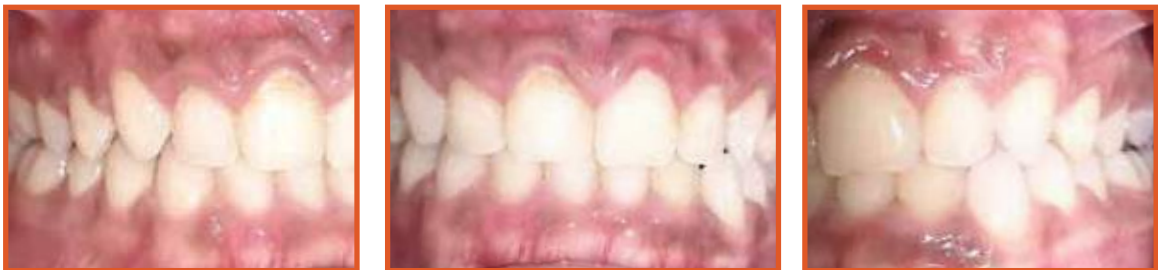

Treatment Plan: Controlled tipping of upper anteriors for space closure
Intrusion planned with upper anteriors for bite correction. Alignment of lower arch done using IPR.

Case Type: Intermediate (25 Sets)

Attachments: Retentive attachments - 16, 14, 24, 26, 36, 34, 44, 46.

Extrusion attachments - 12, 22

Duration of Treatment: 14 months including refinement

Critical Appraisal: Good finish achieved in stipulated time frame

Retention Protocol: Upper and lower lingual bonded retainer,
Removable essix retainer at night time wear for 1 year.

Chief Complaint: Spaces in upper front teeth & malaligned teeth in lower front region

Diagnosis: Angles class 1 malocclusion with spacing in upper anteriors and crowding in lower anteriors.

PRETREATMENT ORAL IMAGES



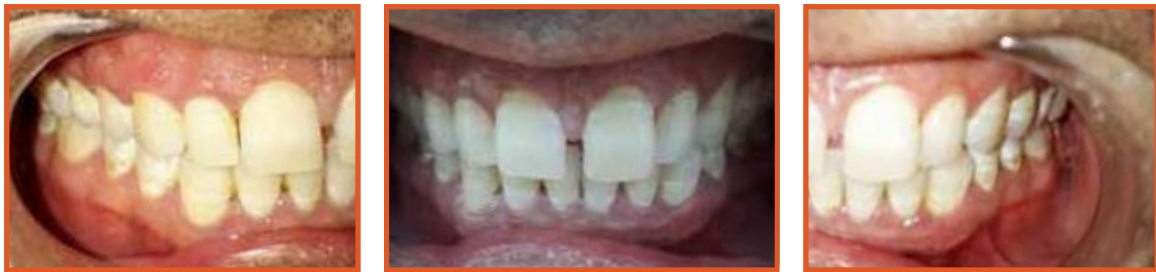

POST TREATMENT ORAL IMAGES



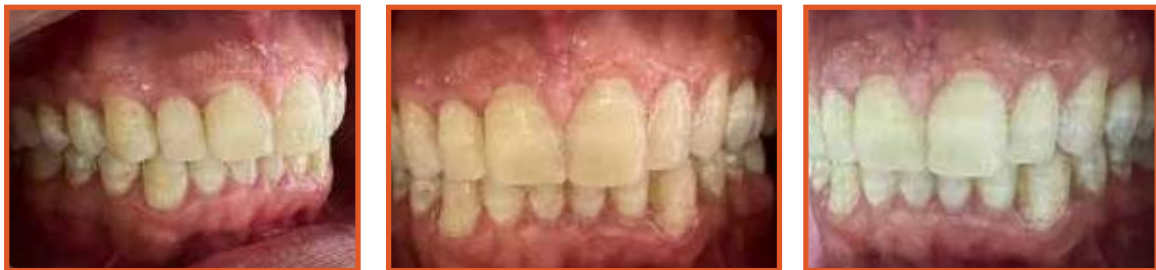

Treatment Plan: Controlled tipping of upper anteriors for space closure

Intrusion planned with upper anteriors for bite correction.

Alignment of lower arch done using full arch IPR in different stages to facilitate staged tooth movements.

Case Type: Lite Case (19 sets)

Attachments: Retentive Attachments - 16, 13, 23, 26, 36, 35, 34, 33, 43, 44, 45, 46.

Extrusion Attachments - 12, 22. Root Control Attachments – 11, 21.

Duration of Treatment: 14 months including refinement.

Critical Appraisal: Good finish achieved in stipulated time frame.

Retention Protocol: Upper and lower lingual bonded retainer

Removable essix retainer at night time wear for 1 year.

Chief Complaint: Spaces in front teeth

Diagnosis: Angles class 1 malocclusion with spacing in upper anteriors and crowding in lower anteriors.

PRETREATMENT ORAL IMAGES



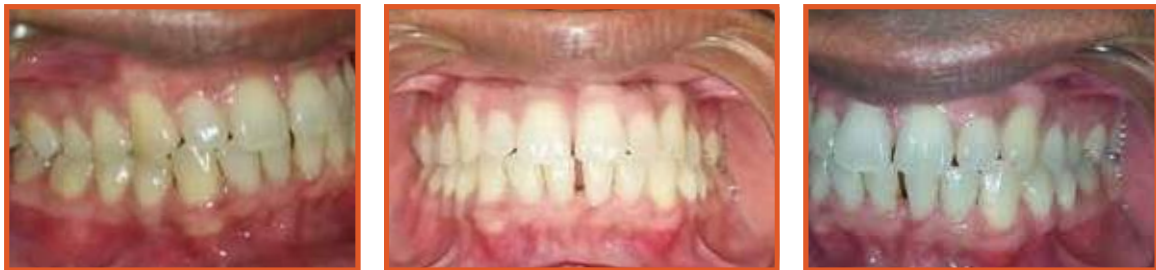

POST TREATMENT ORAL IMAGES



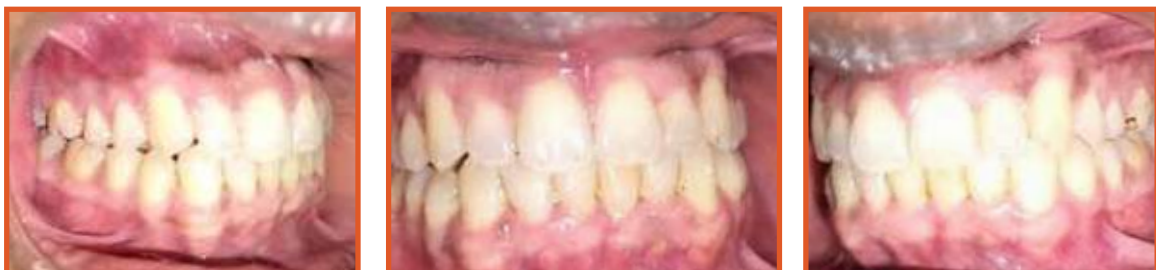

Treatment Plan: • Controlled tipping of upper anteriors for space closure. Intrusion planned with upper anteriors for bite correction. Alignment of lower arch done using IPR. **Case Type:** Lite Case (12 sets) **Attachments:** Retentive Attachments - 16, 26, 36, 34, 44, 46. Extrusion Attachments - 12, 22. Vertical Attachments - 31, 41 **Duration of Treatment:** 6 months **Critical Appraisal:** Good finish achieved in stipulated time frame. **Retention Protocol:** Upper and lower lingual bonded retainer. Removable essix retainer at night time wear for 1 year.

Chief Complaint: Spaces in front teeth

Diagnosis: Angles class II malocclusion with spacing in upper & lower anteriors.

PRETREATMENT ORAL IMAGES



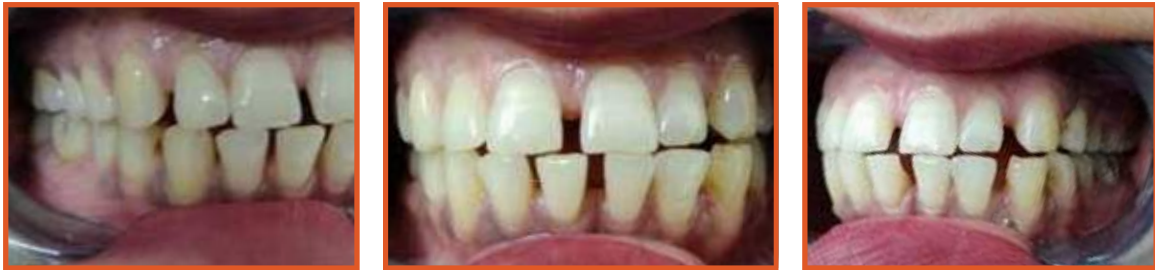

POST TREATMENT ORAL IMAGES



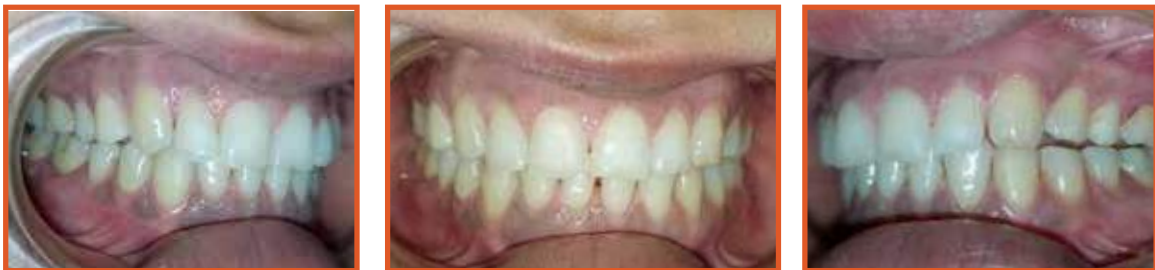

Treatment Plan: Controlled tipping of upper anteriors for space closure Intrusion planned with upper anteriors for bite correction IPR done with bite wedge

Case Type: Intermediate Case (37 sets)

Attachments: Retentive Attachments - 16, 26, 36, 33, 43, 46. Extrusion Attachments - 12, 22. Vertical Attachments - 11, 21 Palatal Attachments - 12, 22. Torque Bevel - 12, 11, 21, 22

Duration of Treatment: 18 & ½ months

Critical Appraisal: Good finish achieved in stipulated time frame.

Retention Protocol: Upper and lower lingual bonded retainer. Removable essix retainer at night time wear for 1 year

NOW CONNECT WITH THE MY DENT TEAM



www.mydentaligners.com

 9849492909

 www.mydentaligners.com

 support@mydentaligners.com