



MyDent
Clear Aligners

CASE COMPENDIUM

Chief Complaint: Anterior spacing and proclination.

Diagnosis: Angles class 1 malocclusion with anterior Spacing.

PRETREATMENT ORAL IMAGES



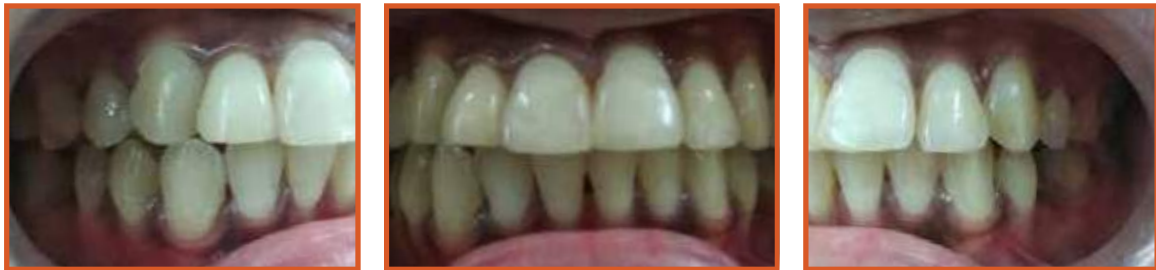

POST TREATMENT ORAL IMAGES



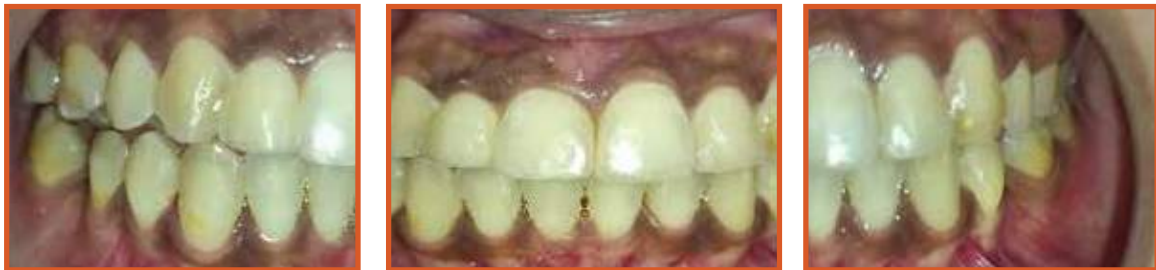

Treatment Plan: Spaces closed and proclination corrected.

Case Type: (42 sets)

Attachments: Retentive attachments: 16, 12, 22, 26, 36, 34, 44, 46.

Buttns with elastics from 37 and 47 to microimplants for molar mesialization.

Duration of Treatment: 21 months including refinements.

Critical Appraisal: Results achieved in time Bite settling required

Retention Protocol: Frenectomy and Upper and lower fixed retention and Removable essix retainer at night time wear for 1 year.

Chief Complaint: Anterior Spacing.

Diagnosis: Angles class 1 malocclusion with anterior Spaces.

PRETREATMENT ORAL IMAGES



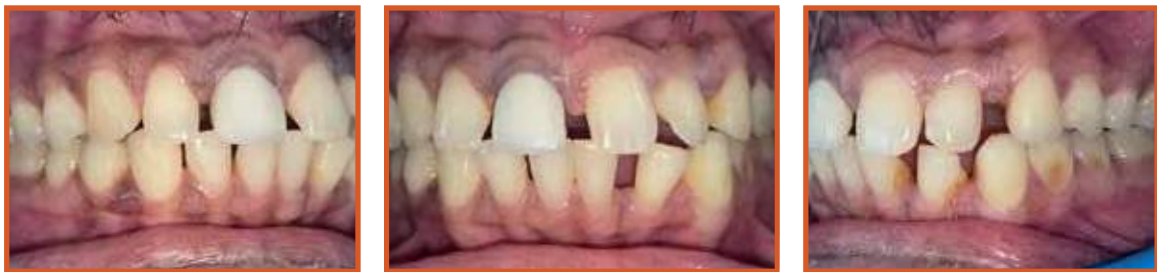

POST TREATMENT ORAL IMAGES



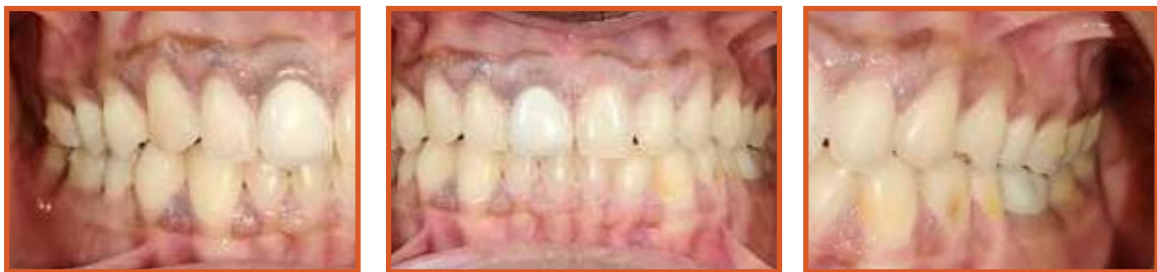

Treatment Plan: Spaces closed.

Case Type: (24 sets)

Attachments: Retentive attachments: 16, 14, 24, 26, 36, 34, 44, 46

Duration of Treatment: 12 months including refinements.

Critical Appraisal: Results achieved in time Bite settling required.

Retention Protocol: : Frenectomy and Upper and lower fixed retention and Removable essix retainer at night time wear for 1 year.

Chief Complaint: Crowding, Crowding correction

Diagnosis: Angles class 1 malocclusion with anterior crowding

PRETREATMENT ORAL IMAGES



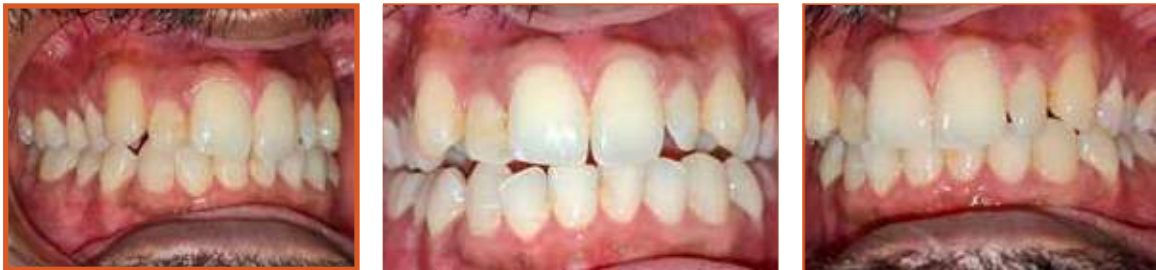

POST TREATMENT ORAL IMAGES



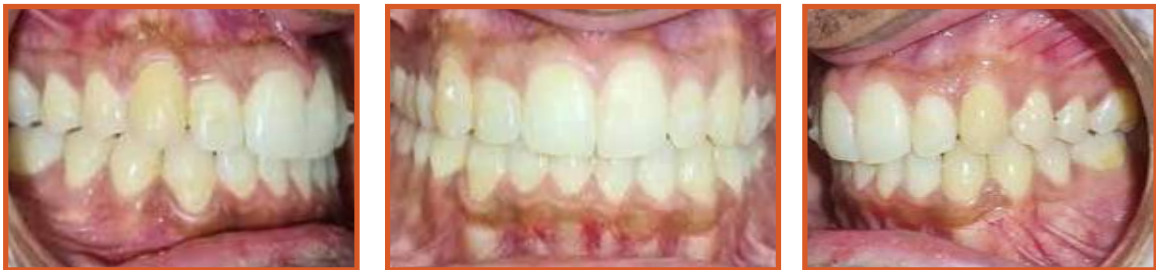

Treatment Plan: Anterior crowding corrected with IPR.

Case Type: (45 sets)

Attachments: Retentive attachments: 16, 14,12, 22, 24, 26, 36, 34 , 32,42, 44, 46

Duration of Treatment: 22.5 months

Critical Appraisal: Results achieved in time Bite settling required.

Retention Protocol: Frenectomy and Upper and lower fixed retention and Removable essix retainer at night time wear for 1 year.

Chief Complaint: Crowding and proclination correction.

Diagnosis: Angles class 1 malocclusion with anterior Crowding and proclination.

PRETREATMENT ORAL IMAGES



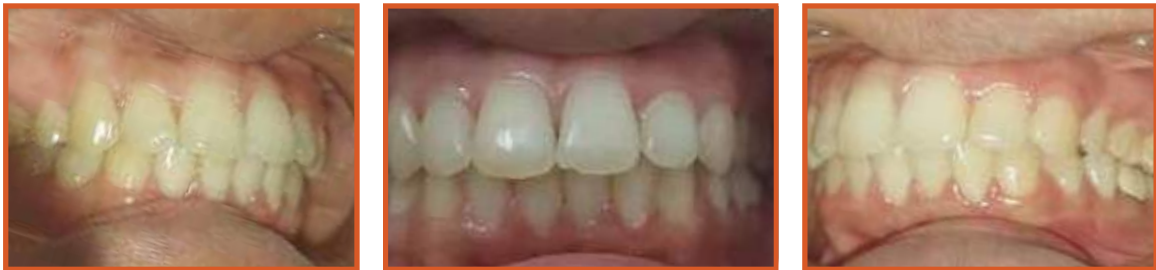

POST TREATMENT ORAL IMAGES



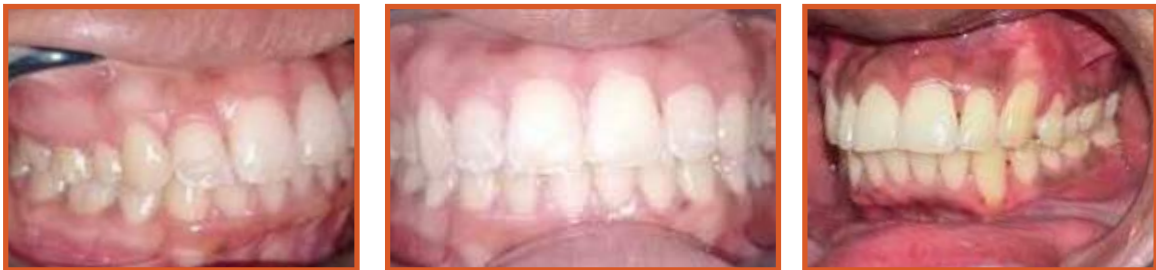

Treatment Plan: Crowding and proclination corrected with IPR.

Case Type: (11 sets)

Attachments: Retentive attachments: 16, 14, 12, 22, 24, 26, 36, 34 , 32,42, 44, 46

Duration of Treatment: 5.5 months

Critical Appraisal: Results achieved in time Bite settling required

Retention Protocol: Frenectomy and Upper and lower fixed retention and Removable essix retainer at night time wear for 1 year.

NOW CONNECT WITH THE MY DENT TEAM



www.mydentaligners.com

 9849492909

 www.mydentaligners.com

 support@mydentaligners.com